

# Effect of Unintentionally Extruded Calcium Hydroxide Paste Including Barium Sulfate as a Radiopaquing Agent in Treatment of Teeth with Periapical Lesions: Report of a Case

Hasan Orucoglu, DDS, PhD, and Funda Kont Cobankara, DDS, PhD

## Abstract

Calcium hydroxide [Ca(OH)<sub>2</sub>] has been widely used as short- or long-term intracanal antibacterial dressing material after endodontic treatment. In general when used in endodontics, Ca(OH)<sub>2</sub> paste is composed of the powder, a vehicle, and a radiopacifier. To provide radiopacity, barium sulfate (BaSO<sub>4</sub>) powder is usually added to the paste. In this case report, BaSO<sub>4</sub>:Ca(OH)<sub>2</sub> powders (ratio 1:8) and distilled water were mixed and applied as dressing material after root canals of mandibular left canine and premolar teeth with periapical lesions. However, the prepared paste was unintentionally extruded into the periapical lesion during application. The patient was seen 12 and 36 months later, at which point periapical healing was evaluated. At this time, it was observed that the periapical lesion had disappeared, but white radiopaque spots were seen at the place where calcium hydroxide remnants had originally been present. The presented case report reveals that when Ca(OH)<sub>2</sub> paste that included BaSO<sub>4</sub> was applied as an intracanal dressing and extruded through the periapical lesion associated with pulpless teeth, it had no detrimental effect. However, healing might take longer when Ca(OH)<sub>2</sub> paste including BaSO<sub>4</sub> is used, so deliberate overextension is not advocated. (*J Endod* 2008; 34:888–891)

## Key Words

Barium sulphate, calcium hydroxide, periapical lesion

---

From the Department of Endodontics, Faculty of Dentistry, Selcuk University, Konya, Turkey.

Address requests for reprints to Dr Hasan Orucoglu, Selcuk University, Faculty of Dentistry, Department of Endodontics, Kampus, 42075 Konya, TR, Turkey. E-mail address: [hasanorucoglu@gmail.com](mailto:hasanorucoglu@gmail.com).

0099-2399/\$0 - see front matter

Copyright © 2008 American Association of Endodontists. doi:10.1016/j.joen.2008.04.012

Calcium hydroxide [Ca(OH)<sub>2</sub>] has been used in dentistry for almost a century (1). Its use in root canal treatment as an intracanal medication has been associated with periradicular healing (2). This was promoted by a series of articles (3, 4) documenting the antibacterial efficacy of Ca(OH)<sub>2</sub> in human root canals. Subsequent studies substantiated these reports (5, 6), and the routine use of Ca(OH)<sub>2</sub> as an interappointment intracanal medicament became widespread.

Ca(OH)<sub>2</sub> is an effective intracanal antibacterial dressing, mainly as a result of its high pH and its destructive effect on bacterial cell walls and protein structures (7). It has been demonstrated that treatment with Ca(OH)<sub>2</sub> as an interim dressing in the presence of large and chronic periapical lesions can create an environment more favorable to healing and encourage osseous repair (8). Ca(OH)<sub>2</sub> is a formless, thin, granular powder with strong basic properties and a density of 2.1. It can dissolve only slightly in water and is insoluble in alcohol. A Ca(OH)<sub>2</sub> paste for use in endodontics is composed of the powder, a vehicle, and a radiopacifier. Ca(OH)<sub>2</sub> mixed with any of the vehicles (aqueous, viscous, or oily) lacks radiopacity and is not easily seen radiographically. This is the main reason that radiopaque materials (barium sulfate [BaSO<sub>4</sub>] and bismuth, and other compounds containing iodine and bromine) are added to the paste, thereby allowing identification of lateral and accessory canals, resorptive defects, fractures, and other structures (9, 10). Nevertheless, in apexification cases, it has been recommended that a Ca(OH)<sub>2</sub> mixture without the addition of a radiopaquer be used because Ca(OH)<sub>2</sub> washout is evaluated by its relative radiodensity in the canal in follow-up appointments (11).

Although during root canal treatment Ca(OH)<sub>2</sub> dressing material might sometimes unintentionally escape through the apex of the tooth, in the presence of large and chronic periapical lesions, the deliberate placement of Ca(OH)<sub>2</sub> beyond the confines of the root canal and into the periradicular tissues has also been advocated. Some speculate that this has a direct effect on inflamed tissue and epithelial cystic linings and that it favors periapical healing and encourages osseous repair (12). Such deliberate overextension is not, however, widely advocated because periapical extrusion of Ca(OH)<sub>2</sub> can have damaging effects. Reports dealing with bone necrosis and continuing inflammatory responses in repaired mechanical perforations (13), the neurotoxic effects of root canal sealers (14, 15), cytotoxicity on cell cultures (16), damaged epithelium with or without cellular atypical when applied on hamster cheek pouches (17), cellular damage after early Ca(OH)<sub>2</sub> dressing of avulsed teeth (18), and necrosis of buccal gingiva and mucosa after periradicular overextension caused by alkaline burn (19) have been presented.

In endodontics, BaSO<sub>4</sub> is often used as a radiopaquing agent in Ca(OH)<sub>2</sub> pastes. Insoluble BaSO<sub>4</sub> is inexpensive and nontoxic. But when Ca(OH)<sub>2</sub> paste including BaSO<sub>4</sub> is extruded beyond the apex, the BaSO<sub>4</sub> can obscure the apex and is not readily resorbed over time. Therefore, healing after the use of Ca(OH)<sub>2</sub> paste might take longer, or this situation might make a radiographic interpretation of osseous healing more difficult (9). Furthermore, the effect of overflow of Ca(OH)<sub>2</sub> paste including a BaSO<sub>4</sub> and/or another radiopaque agent into the periradicular tissues on the healing of periapical lesions is not completely understood. Therefore, most clinicians prefer to use pure



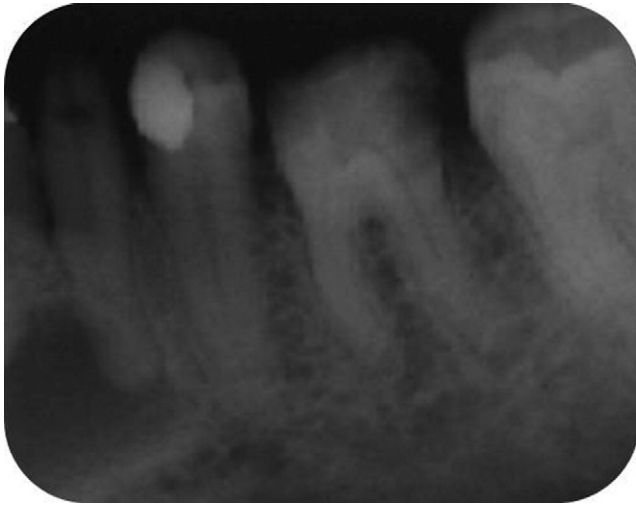

**Figure 1.** Radiograph of the left mandibular canine and premolar teeth with periapical radiolucency.

Ca(OH)<sub>2</sub> because they believe that the ingredients of commercial preparations might retard or delay the reparative processes they seek (9).

Also, in orthopedic surgery, BaSO<sub>4</sub> is commonly added to bone cement, resulting in radiopacity and aiding with radiologic assessment (20). But there is evidence that BaSO<sub>4</sub> causes a significant pathologic response in the tissue surrounding the injection area. Intradermal injection of BaSO<sub>4</sub> into animals is known to cause a foreign-body inflammatory reaction (21). BaSO<sub>4</sub> has also been shown to intensify the release of inflammatory mediators in response to polymethylmethacrylate (PMMA) particles (22). A study done by Sabokbar et al. (20) suggested that radiopaque agents in bone cement might contribute to the resorption of aseptic loosening by enhancing macrophage-osteoclast differentiation. Research done by Ingham et al. (23) suggested that the addition of radiopaque additives to bone cement might increase the capacity of the debris to induce osteolysis. In another study, Wimhurst et al. (24) found that particles of bone cement appear to promote osteolysis at the bone-implant interface, and that this effect is most marked when BaSO<sub>4</sub> is used as the radiopaque agent. Acarturk et al. (25) studied the impact of BaSO<sub>4</sub> on remodeling and regeneration in rabbits with tibial defects that were treated with the Norian skeletal repair system (SRS). The study found that standard SRS and SRS with BaSO<sub>4</sub> appeared to be biocompatible and osteoconductive. There was no evidence of either inflammation or fibrous tissue around the implant materials or at the bone-material interfaces. But in SRS with BaSO<sub>4</sub>, the residual BaSO<sub>4</sub> was localized to the intramedullary canal of the tibia.

In this case report, the effect of accidental and voluminous Ca(OH)<sub>2</sub> with BaSO<sub>4</sub> overextensions into periradicular lesions and tissues on the prognosis of periapical healing in the mandibular left canine and premolar teeth with periapical lesions was evaluated.

### Case Report

A 42-year-old man was referred to our clinic for endodontic treatment of his mandibular left canine and premolar teeth with a history of trauma. The teeth were clinically asymptomatic. There was no intraoral sinus tract related to teeth. A routine periapical radiograph revealed the presence of a periradicular lesion in association with the teeth. Thermal and electric pulp tests confirmed that the teeth were nonvital. The patient reported that 2 or 3 months before this appointment, he had experienced swelling and pain in the left mandible after having suffered a blow to the area. He was taking penicillin prescribed by his referring

dentist. There was no evidence of current swelling or tooth mobility. No signs of an active sinus tract were seen.

Endodontic treatment was initiated in both teeth. The teeth were opened without anesthesia. Root canals were dry, and there was no apical exudation. The root canals were cleaned and shaped up to a master apical file #55 (Kerr, Romulus, MI), according to the step-back technique, by using 2 mL 5.25% sodium hypochlorite (NaOCl) solution between each file. Afterwards, the root canals were dried with sterile paper points (SPI Dental Mfg, Inc, Inchon, Korea), and Ca(OH)<sub>2</sub> powder was mixed with BaSO<sub>4</sub> powder (ratio 1:8) and distilled water and placed into root canals of both teeth by using a lentulo spiral (Fig. 1). During this procedure, the mixture was accidentally extruded into the periapical lesion (Fig. 2). No pain was reported during the placement of the Ca(OH)<sub>2</sub> paste.

The patient was seen again after 1 week. During the second appointment, he reported that he had experienced slight sensitivity on the day after the placement of Ca(OH)<sub>2</sub>, and that it had disappeared the next day. During this second appointment, root canals were reirrigated with 5.25% NaOCl and dried with paper points. A new Ca(OH)<sub>2</sub> dressing was not put in place. The root canals were finally obturated with AH Plus (Dentsply DeTrey GmbH, Konstanz, Germany) + gutta-percha (Dident Group International, Inc, ChongJu City, Korea) by using the cold lateral condensation technique.

After root canal treatment, the patient was seen again 12 and then 36 months later. During these appointments, the control radiograph revealed remnants of the calcium hydroxide dressing in the periradicular region; in addition, the periapical lesion was seen to have healed (Fig. 3).

### Discussion

The presented case report showed that when a Ca(OH)<sub>2</sub> paste including BaSO<sub>4</sub> was applied as an intracanal dressing and extruded through the periapical lesion associated with pulpless teeth, there was no detrimental effect; throughout the period after the Ca(OH)<sub>2</sub> paste



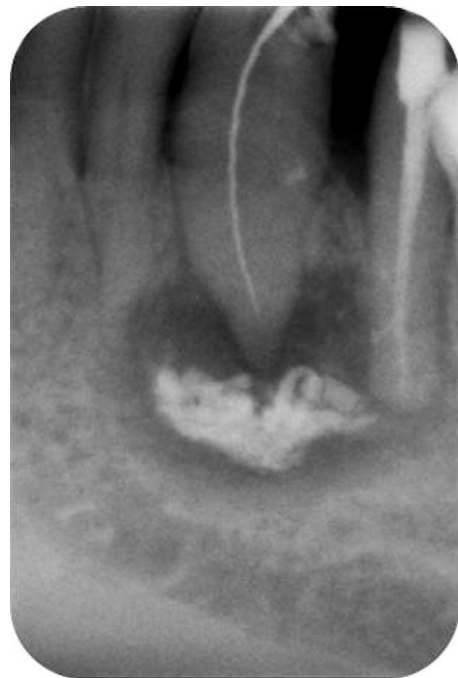

**Figure 2.** Radiograph after placement of an intracanal Ca(OH)<sub>2</sub> paste dressing with unintentional periapical overextension.



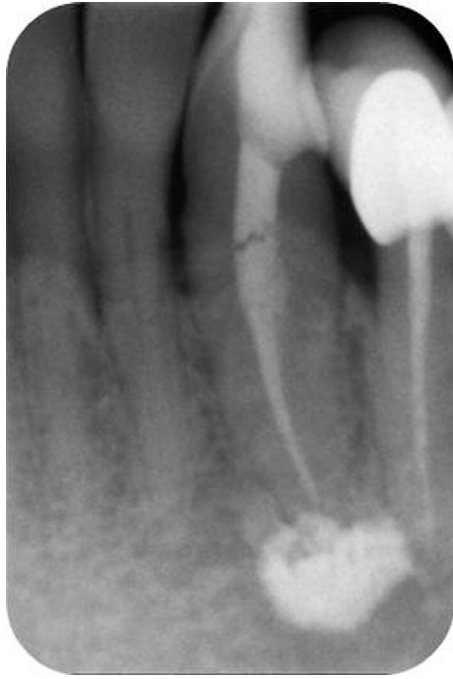

**Figure 3.** The 36-month control radiograph showing healing of the apical lesion and the presence of a white radiopaque spot at the place where calcium hydroxide remnants were originally present.

was extruded, the teeth were continuously free of symptoms. But in the present case, complete resorption of the paste did not occur, although the periradicular and periextrusion radiolucency disappeared. A possible explanation for the incomplete resorption of paste might be that the paste contains BaSO<sub>4</sub>. When Ca(OH)<sub>2</sub> is extruded beyond the apex, the BaSO<sub>4</sub> can obscure the apex and is not readily resorbed over time (9). Therefore, the healing property of Ca(OH)<sub>2</sub> paste might take longer to work effectively (9). In addition, BaSO<sub>4</sub> demonstrates a residual radiopacity (9). A study by Webber et al. (26) suggested that a reduction of the usual ratio of BaSO<sub>4</sub>:Ca(OH)<sub>2</sub> to 1:8 will reduce the problem of residual radiopacity at the root apex. However, in one case, radiopaque remnants of the paste were still obscuring the apex of a treated tooth after 21 months. This made a radiographic interpretation of osseous healing more difficult. Residual radiopacity is due to the inability of the body to resorb insoluble BaSO<sub>4</sub>. Consequently, the paste with BaSO<sub>4</sub> might cause problems with the radiographic interpretation of the healing process because of its unresorbable properties. Only 0.02 g of BaSO<sub>4</sub> can be dissolved in 100 mL of water. Although it has also been proposed that practitioners use resorbable iodine compounds like diatrizoate or iohalamate instead of BaSO<sub>4</sub>, these do not have a significant effect on the length of the healing period (9).

Vernieks and Messer (27) suggested that extrusion of Ca(OH)<sub>2</sub> beyond the apex might be a cause of the lack of early healing of periapical lesions. De Moor and De Witte (8) evaluated the effect of accidental and voluminous Ca(OH)<sub>2</sub> overextensions into periradicular lesions and tissues on the prognosis of periapical healing. They also reported that in the cases of extensive Ca(OH)<sub>2</sub> overextension, repair took more than 6 months to be complete. Also, researchers observed that complete resorption of the paste including BaSO<sub>4</sub> did not occur, although the periradicular and periextrusion radiolucency disappeared. In the present case, it took approximately 36 months for periradicular radiolucency to disappear. Therefore, our finding confirms the findings of those researchers.

In orthopedic surgery, several studies reported that the presence of BaSO<sub>4</sub> can negatively influence the mechanical properties of the bone

cement. Research by Ginebra et al. (28) showed that the presence of BaSO<sub>4</sub> particles results in a decrease of the tensile strength when compared with the use of radiolucent cement. The work of Haas et al. (29) showed that cement containing BaSO<sub>4</sub> possesses lower tensile and transverse strength and a lower modulus of rupture compared with radiolucent counterparts. For this reason, BaSO<sub>4</sub>, radiopaque agent used in endodontics, might also cause problems by altering the manipulative properties of Ca(OH)<sub>2</sub>. Alacam et al. (9) suggested that some deviations in the paste consistency might form when powders of Ca(OH)<sub>2</sub> and BaSO<sub>4</sub> were mixed with pure water. According to the researchers, because the water affinity of BaSO<sub>4</sub> and Ca(OH)<sub>2</sub> powders in different concentrations differed, the amount of water that was sufficient to make the ideal paste would also be different. To establish an ideal paste consistency, the water affinity of each powder should be determined and the concentrations prepared (9). Therefore, in the presented case, the long healing period might also be related to the consistency of paste together with the amount of extruded paste and the dimension of the lesion.

Consequently, although extensive extrusion of Ca(OH)<sub>2</sub> paste including BaSO<sub>4</sub> through the periapical lesion associated with pulpless teeth has no detrimental effect, deliberate overextension is not advocated because BaSO<sub>4</sub> has unknown effects on the healing process.

## References

1. Siqueira JF Jr, Lopes HP. Mechanisms of antimicrobial activity of calcium hydroxide: a critical review. *Int Endod J* 1999;32:361–9.
2. Sjogren U, Figdor D, Spangberg L, Sundqvist G. The antimicrobial effect of calcium hydroxide as a short-term intracanal dressing. *Int Endod J* 1991;24:119–25.
3. Bystrom A, Claesson R, Sundqvist G. The antibacterial effect of camphorated paramonochlorophenol, camphorated phenol and calcium hydroxide in the treatment of infected root canals. *Endod Dent Traumatol* 1985;1:170–5.
4. Bystrom A, Sundqvist G. The antibacterial action of sodium hypochlorite and EDTA in 60 cases of endodontic therapy. *Int Endod J* 1985;18:35–40.
5. Orstavik D, Kerekes K, Molven O. Effects of extensive apical reaming and calcium hydroxide dressing on bacterial infection during treatment of apical periodontitis: a pilot study. *Int Endod J* 1991;24:1–7.
6. Sjogren U, Hagglund B, Sundqvist G, Wing K. Factors affecting the long-term results of endodontic treatment. *J Endod* 1990;16:498–504.
7. Hauman CH, Love RM. Biocompatibility of dental materials used in contemporary endodontic therapy: a review. Part 1. Intracanal drugs and substances. *Int Endod J* 2003;36:75–85.
8. De Moor RJ, De Witte AM. Periapical lesions accidentally filled with calcium hydroxide. *Int Endod J* 2002;35:946–58.
9. Alacam T, Gorgul G, Omurlu H. Evaluation of diagnostic radiopaque contrast materials used with calcium hydroxide. *J Endod* 1990;16:365–8.
10. Smith GN, Woods S. Organic iodine: a substitute for BaSO<sub>4</sub> in apexification procedures. *J Endod* 1983;9:153–5.
11. Trope M, Chivian N, Sigurdsson A, Vann WF Jr. Traumatic injuries. In: Cohen S, Burns RC, eds. *Pathways of the pulp*. 8th ed. St Louis, MO: Mosby Inc, 2002:603–49.
12. Tronstad L, Andreasen JO, Hasselgren G, Kristerson L, Riis I. pH changes in dental tissues after root canal filling with calcium hydroxide. *J Endod* 1981;7:17–21.
13. Himel VT, Brady J Jr, Weir J Jr. Evaluation of repair of mechanical perforations of the pulp chamber floor using biodegradable tricalcium phosphate or calcium hydroxide. *J Endod* 1985;11:161–5.
14. Rowe AH. Damage to the inferior dental nerve during or following endodontic treatment. *Br Dent J* 1983;155:306–7.
15. Boiesen J, Brodin P. Neurotoxic effect of two root canal sealers with calcium hydroxide on rat phrenic nerve in vitro. *Endod Dent Traumatol* 1991;7:242–5.
16. Alacam T, Omurlu H, Ozkul A, Gorgul G, Misirligil A. Cytotoxicity versus antibacterial activity of some antiseptics in vitro. *J Nihon Univ Sch Dent* 1993;35:22–7.
17. Dunham LJ, Muir CS, Hamner JE 3rd. Epithelial atypia in hamster cheek pouches treated repeatedly with calcium hydroxide. *Br J Cancer* 1966;20:588–93.
18. Andreasen JO, Kristerson L. The effect of extra-alveolar root filling with calcium hydroxide on periodontal healing after replantation of permanent incisors in monkeys. *J Endod* 1981;7:349–54.
19. De Bruyne MA, De Moor RJ, Raes FM. Necrosis of the gingiva caused by calcium hydroxide: a case report. *Int Endod J* 2000;33:67–71.

20. Sabokbar A, Fujikawa Y, Murray DW, Athanasou NA. Radio-opaque agents in bone cement increase bone resorption. *J Bone Joint Surg Br* 1997;79:129–34.
21. Adams DO. The granulomatous inflammatory response: a review. *Am J Pathol* 1976;84:164–92.
22. Lazarus MD, Cuckler JM, Schumacher HR Jr, Ducheyne P, Baker DG. Comparison of the inflammatory response to particulate polymethylmethacrylate debris with and without barium sulfate. *J Orthop Res* 1994;12:532–41.
23. Ingham E, Green TR, Stone MH, Kowalski R, Watkins N, Fisher J. Production of TNF-alpha and bone resorbing activity by macrophages in response to different types of bone cement particles. *Biomaterials* 2000;21:1005–13.
24. Wimbhurst JA, Brooks RA, Rushton N. The effects of particulate bone cements at the bone-implant interface. *J Bone Joint Surg Br* 2001;83:588–92.
25. Acarturk O, Lehmicke M, Aberman H, Toms D, Hollinger JO, Fulmer M. Bone healing response to an injectable calcium phosphate cement with enhanced radiopacity. *J Biomed Mater Res B Appl Biomater* 2007;20 (Epub ahead of print).
26. Webber RT, Schwiebert KA, Cathey GM. A technique for placement of calcium hydroxide in the root canal system. *J Am Dent Assoc* 1981;103:417–21.
27. Vernieks AA, Messer LB. Calcium hydroxide induced healing of periapical lesions: a study of 78 non-vital teeth. *J Br Endod Soc* 1978;11:61–9.
28. Ginebra MP, Albuixech L, Fernandez-Barragan E, et al. Mechanical performance of acrylic bone cements containing different radiopacifying agents. *Biomaterials* 2002;23:1873–82.
29. Haas SS, Brauer GM, Dickson G. A characterization of polymethylmethacrylate bone cement. *J Bone Joint Surg Am* 1975;57:380–91.